Deep-Learning-based Segmentation of Organs-at-Risk in the Head for MR-assisted Radiation Therapy Planning

László Ruskó¹, Marta E. Capala³, Vanda Czipczer¹, Bernadett Kolozsvári¹, Borbála Deák-Karancsi¹, Renáta Czabány², Bence Gyalai², Tao Tan¹, Zoltán Végváry⁵, Emőke Borzasi⁵, Zsófia Együd⁵, Renáta Kószó⁵, Viktor Paczona⁵, Emese Fodor⁵, Chad Bobb⁸, Cristina Cozzini⁷, Sandeep Kaushik⁷, Barbara Darázs², Gerda M. Verduijn³, Rachel Pearson⁶, Ross Maxwell⁶, Hazel Mccallum⁶, Juan A. Hernandez Tamames⁴, Katalin Hideghéty⁵, Steven F. Petit³ and Florian Wiesinger⁷

¹GE Healthcare, Budapest, Hungary

²GE Healthcare, Szeged, Hungary

³Erasmus MC Cancer Institute, Department of Radiation Oncology, Rotterdam, The Netherlands

⁴Erasmus MC, Department of Radiology and Nuclear Medicine, Rotterdam, The Netherlands

⁵University of Szeged, Department of Oncotherapy, Szeged, Hungary

⁶Newcastle University, Northern Institute for Cancer Research, Newcastle, U.K.

⁷GE Healthcare, Munich, Germany

⁸GE Healthcare, Milwaukee, U.S.A.

Keywords: Organ-at-Risk, Head, Radiation Therapy, MRI, Segmentation, Deep Learning, U-Net.

Abstract:

Segmentation of organs-at-risk (OAR) in MR images has several clinical applications; including radiation therapy (RT) planning. This paper presents a deep-learning-based method to segment 15 structures in the head region. The proposed method first applies 2D U-Net models to each of the three planes (axial, coronal, sagittal) to roughly segment the structure. Then, the results of the 2D models are combined into a fused prediction to localize the 3D bounding box of the structure. Finally, a 3D U-Net is applied to the volume of the bounding box to determine the precise contour of the structure. The model was trained on a public dataset and evaluated on both public and private datasets that contain T2-weighted MR scans of the head-and-neck region. For all cases the contour of each structure was defined by operators trained by expert clinical delineators. The evaluation demonstrated that various structures can be accurately and efficiently localized and segmented using the presented framework. The contours generated by the proposed method were also qualitatively evaluated. The majority (92%) of the segmented OARs was rated as clinically useful for radiation therapy.

1 INTRODUCTION

Head-and-neck cancers are one of the most common cancers worldwide causing more than 200 000 deaths per year (Tong et al., 2018). Radiation therapy (RT) is an important treatment option for head-and-neck cancer. In a state-of-the-art radiation therapy treatment plan, radiation dose is shaped precisely to the tumor. In that way, high energy photon/particle beams can eradicate cancer cells while sparing as much healthy tissues as possible. In the treatment preparatory phase accurate definition of the target volumes and organs-at-risk is essential. In the current clinical practice, the planning phase of radiation therapy is highly dependent on computer tomography (CT) scans, hence it provides the electron density data for the dose calculation algorithms. Therefore, it is common practice that the structure contouring takes place on the CT scans using information of further, more sensitive imaging modalities either separately or in fusion to the planning CT scans. Magnetic resonance (MR) is becoming more and more widespread as an additional imaging modality, due to its high contrast for soft tissues, high spatial resolution, non-ionizing radiation and non-invasive nature. These properties render MR imaging superior to the CT for cancer diagnosis and treatment planning, as precise detection and localization of the tumorous growth and surrounding organs-at-risk

31

Ruskó, L., Capala, M., Czipczer, V., Kolozsvári, B., Deák-Karancsi, B., Czabány, R., Gyalai, B., Tan, T., Végváry, Z., Borzasi, E., Együd, Z., Kószó, R., Paczona, V., Fodor, E., Bobb, C., Cozzini, C., Kaushik, S., Darázs, B., Verduijn, G., Pearson, R., Maxwell, R., Mccallum, H., Hernandez Tamames, J., Hideghéty, K., Petit, S. and Wiesinger, F. Deep-Learning-based Segmentation of Organs-at-Risk in the Head for MR-assisted Radiation Therapy Planning. DOI: 10.5220/0010235000310043

In Proceedings of the 14th International Joint Conference on Biomedical Engineering Systems and Technologies (BIOSTEC 2021) - Volume 2: BIOIMAGING, pages 31-43 ISBN: 978-989-758-490-9

Copyright © 2021 by SCITEPRESS - Science and Technology Publications, Lda. All rights reserved

(OARs) is crucial. For this reason, MR-only RT planning solutions are under heavy research, where the required electron density data is derived from a pseudo-CT created from the MR scan (Wiesinger et al., 2018). This workflow would be more convenient for the patient, as one single MR examination would deem enough for RT planning, as opposed to current practice where the patient is scanned on different imaging devices, often several times. Moreover, the additional radiation dose from the CT scan could also be avoided.

Currently, the standard clinical practice often consists of manual contouring of OARs, which is performed for various structures slice-by-slice by experienced clinicians. This process is time consuming (takes usually several hours per patient), expensive and introduces inconsistencies due to both intra- and inter-observer variabilities (Chlebus et al., 2019). The unmet need for precise and automated segmentation tools is unquestionable. Deep-learningbased methods for image segmentation can bridge the limitations of traditional atlas and machine learning algorithms which are less suited to generalize for unseen patient anatomies. Convolutional neural networks (CNNs) are frequently used in medical image analysis. In 2018, a model-based segmentation method was proposed (Orasanu et al., 2018) applying a CNN-based boundary detector to get better results compared to the boundary detector using classic gradient-based features. In the past few years U-Net architectures (Ronneberger et al., 2015) became the new state-of-the-art for image segmentation. For example, a method proposed in (Mlynarski et al., 2019) uses a 2D U-Net for multi-class segmentation of 11 head organs and applies a graph-based algorithm that forces the connectivity between neighbouring organs. Both, Lei et al. (2020) and Chen et al. (2019) developed a framework that first localizes and then segments 8 and 6 head-and-neck OARs, respectively. The method proposed in (Lei et al., 2020) utilizes 3D Faster R-CNN to detect the locations of OARs and uses attention U-Net to segment them, while the algorithm in (Chen et al., 2019) uses standard 3D U-Nets (Çiçek et al., 2016) in a cascade manner in a way that it uses prior segmentations (e.g. brainstem and eyes) to determine the bounding box of the next target OAR (e.g. optic nerves). Our proposed method utilizes a similar approach, where the target OAR is first roughly localized and then fine-segmented.

The presented method describes a U-Net deep neural network architecture to segment various OARs in the head region, crucial for radiotherapy planning. As an initial step for head-and-neck OAR segmentation, we aim to segment a total of 15 relevant structures in this region, including structures of the optic system (eyeballs, lenses, lacrimal glands, optical nerves, chiasm), as well as the brain, brainstem, pituitary gland, cochleas, and patient body contour. Examples of these structures are shown in Figure 1.

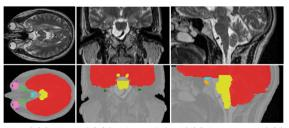

lens (L/R)
eyeball (L/R)
lacrimal gland (L/R)
optic nerve (L/R)
chiasm
brainstem
brain
pituitary gland
cochlea (L/R)
body

Figure 1: Manual annotations of organs-at-risk in head region. Upper row: T2-weighted MR images in axial, coronal and sagittal directions, respectively. Lower row: manual annotations of the 15 organs-at-risk.

The difficulties in segmenting organs within the head region, originates from suboptimal image resolution and low contrast between neighbouring tissues. For better segmentation, we developed a twostage framework for separately locating the target OAR with 3 slice-based 2D models and segmenting it with a 3D model. Additionally, for larger structures (body, brain), which might not be completely covered on the scan, only one 2D model is utilized for segmentation.

The proposed method differs from the algorithm in (Chen et al., 2019) as it is not a cascaded approach, so the segmentation of OARs does not depend on the segmentation of other OARs, similarly to the method in (Lei et al., 2020). Additionally, different models are trained independently for each organ unlike in (Mlynarski et al., 2019). Another main difference from the previously mentioned state-of-the-art methods is that the proposed method is applied to segment more OARs in the head region. Furthermore, the models' accuracy is also evaluated on an unseen dataset with different MR image acquisition settings from a separate source than the source of the training dataset.

2 METHODS

The proposed method is based on deep learning image segmentation. The algorithm starts with a localization step that involves training 2D U-Net models on axial, coronal and sagittal planes, fusing their prediction maps, and using it to determine the location of each organ by a surrounding 3D bounding box. After this step, the proper image part with a safety margin is cropped from the 3D image and a 3D U-Net model is used to segment this smaller area. This approach results in significantly less false positive voxels in the segmentation and allows considerably faster model training and inferencing.

This section describes the image datasets used in this study, the model architecture, the details of the model training, and the applied pre- and postprocessing methods.

2.1 Image Dataset

The image dataset incorporated in this work is a combination of a publicly available dataset and a private database. The public dataset is from the RT-MAC (Radiation Therapy – MRI Auto-Contouring) challenge hosted by the American Association of Physicists in Medicine (AAPM), referred to as AAPM dataset (Cardenas et al., 2019). The AAPM dataset (available at The Cancer Imaging Archive (TCIA) website (Clark et al., 2013)) includes 55 T2-weighted images of the head-and-neck region with 2 mm slice thickness and 0.5 mm pixel spacing, acquired with Siemens Magnetom Aera 1.5T scanner. All scans have a matrix size of 512x512x120 points and a squared 256 mm field of view. In most of the scans, the top of the head is missing.

The private database (acquired by our clinical partners) consists of 24 T2-weighted MR images depicting the head-and-neck area, scanned using different T2-weighted MR sequences (2D PROPELLER, 2D FRFSE, 3D CUBE), with slice thickness between 0.5 and 3 mm. These scans were acquired on volunteers, using GE scanners (MR750w, SIGNA (PET/MR, Artist, Architect)). These scans, unlike the ones in the AAPM dataset, are not uniform, and differ in MR image parameter settings (e.g. resolution, pixel spacing). The models in this study were trained solely on the publicly available dataset and evaluated on both the public and private databases.

Manual labelling for the AAPM dataset was done by medical students under the supervision of a medical doctor experienced in clinical delineation, according to the RTOG and DAHANCA guidelines (Brouwer et al., 2015). The list of structures was defined together with radiation oncology specialists, prioritizing those structures that are important for RT planning of head-and-neck tumors. Irradiating these structures above dose constraints would cause severe side effects. For example if the anterior visual pathways – optic nerves and chiasm – are exposed to excessive radiation, it may lead to radiation-induced optic neuropathy, which is defined as a sudden, painless, irreversible visual loss in one or both eyes occurring up to years after radiation treatment (Akagunduz et al., 2017). Excessive radiation exposure can be avoided by optimizing irradiation parameters, like dose, beam shape and direction.

As not all scans included every organ (e.g. in some scans only half of the eyeballs were present), the number of manual segmentations varies for each structure. The number of contours per structure can be found in Table 1, where positive slices refer to the (axial) slices in every MR image in the AAPM dataset that contain the structure and negative slices are the ones that does not contain the structure.

Table 1: Number of contours drawn in the AAPM datasets and the count of positive and negative (axial) slices per organ (left side/right side). (g.:gland).

Structure	No. of	Pos.	Neg. slices
	contours	slices	
eye (L/R)	22/22	290/287	2350/2353
lens (L/R)	22/22	113/115	2527/2525
lacrimal g.(L/R)	22/22	179/175	2461/2465
optic nerve (L/R)	36/36	158/162	4162/4158
chiasm	35	97	4103
brain	31	1244	2476
brainstem	30	975	2625
pituitary g.	28	108	3252
cochlea (L/R)	31/31	79/73	3641/3647
body	29	3480	0

The contoured cases were separated into 3 subsets (training, validation, and testing) using 60:20:20 ratio. The number of the training and validation samples varied organ by organ, however, the test set included the same 5 cases for all organs. The trainvalidation- and test samples were used to optimize the model, to select the best model, and to evaluate the best model, respectively. For each organ the same train/validation/test separation was used for both 2D and 3D segmentation models.

From the private dataset (that was only used during evaluation) 5 out of 24 scans were selected for quantitative evaluation. The annotations for all 15 structures on these scans were defined by radiation oncologists. In all of the private cases the segmentation result was qualitatively evaluated. The manual contour is referred to as gold standard in the rest of the paper.

2.2 Preprocessing

The following preprocessing was applied to the image dataset before model training and inferencing. First, the voxel size was normalized to be nearly equal to 1x1x1 mm (using integer factor for up or down-sampling). Then, the images were cropped or padded with zero voxels to have 256x256x256 resolution. Finally, min-max normalization was applied to intensity values, such that the intensity belonging to 99.9 histogram percentile was used instead of the global intensity maximum.

Additional preprocessing was applied to the image in case of body segmentation, which attempts to eliminate background noise using multilevel thresholding of Otsu's method and morphological operations (including closing, dilation, and removal of air objects connected to the edge of the image).

2.2.1 Harmonization

The scans in the private database have different intensity range compared to the AAPM dataset. Therefore, an image harmonization step was introduced prior to the data preprocessing, which changes the intensity of the image to be statistically similar to the reference image chosen from the training samples.

For image harmonization, each MR volume I was decomposed into images belonging to different energy band images: { L_i , i = 1, ..., B} using:

$$L_0(x) = I(x), L_i(x) = L_{i-1}(x) * G(x;\sigma_i)$$
 (1)

where G is a Gaussian kernel and σ_i is randomly selected increasing number. Furthermore, let

$$I_i(x) = L_{i-1}(x) - L_i(x), for i = 1, ..., B - 1$$
 (2)

$$I_{\rm B}(x) = L_{\rm B-1}(x) \tag{3}$$

The above energy bands are computed for a reference image (of the AAPM dataset). The aim is to make the statistics (i.e. mean and standard deviation) of the energy bands belonging to an input (in) image similar to that of the reference (ref) image:

$$I_i^{harm} = \left(I_i^{in} - mean_i(I_i^{in})\right) \cdot \frac{std_i(I_i^{ref})}{std_i(I_i^{in})} + mean_i(I_i^{ref}) \quad (4)$$

The harmonized image is computed by adding the modified energy band images $\{I_i^{harm}, i = 1, ..., B\}$.

An example of the input, output and reference image and their histograms is shown in Figure 2. The motivation for this preprocessing step is to reduce unwanted variability introduced by MR parameter settings and to adjust the images of the private dataset used for evaluation such as to be similar to the training examples from the AAPM dataset. The harmonization was only applied to the private dataset before the evaluation.

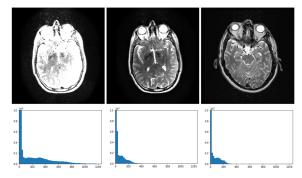

Figure 2: Image harmonization. In the upper row, the input, the harmonized and the reference image is shown, respectively. The lower row shows their histograms in the same order.

2.3 2D Model

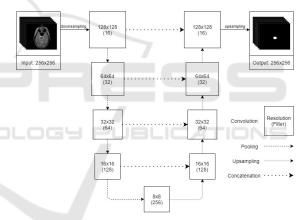

Figure 3: Architecture of the 2D segmentation model used for localization. The axial model is depicted on the figure, but the same architecture is used for coronal and sagittal models, as well.

The 2D model's architecture (shown in Figure 3) is a state-of-the-art U-Net, which is used to segment structures on axial, coronal, or sagittal slices independently (i.e. not using 3D information). The size of the input is a 256x256 single-channel matrix representing one slice of the MR image which resolution is halved to 128x128 with a voxel size of 2x2x2 mm. The output is a 128x128 matrix with prediction values, where 1 is the highest probability indicating the presence of the organ, and 0 is the lowest. The size of the output is increased to 256x256 using upsampling as the last layer.

The model has 4 levels, at each level there are 2 consecutive convolution filters (with 3x3 kernel) with batch normalization before the ReLU activation layers. The number of filters is equal to 16 at the input resolution and doubles after each pooling layer. The model has 4 pooling layers (with 2x2 pool size), so the resolution decreases to 8x8 (with 256 filters) at the "bottom" of the network. Subsequently, the image is gradually upsampled to the original resolution using skip connections at each resolution level.

Each 2D model was trained for 75 epochs, except the brain and body model, where the number of epochs was set to 30. In each epoch 100% of positive (including the organ) and the same number of negative (not including the organ) slices were used. Due to randomization, most of the negative slices are used for training. For example, chiasm is detected in 97 positive slices (vide in Table 1), thus only 97 out of 4103 negative slices are selected randomly in each epoch. Note that less samples were used during training than reported in Table 1, since that includes all (train/validation/test) cases. This approach accelerates and stabilizes the learning process and increases the accuracy of the final model. Adam optimizer was used with 8 batch size. The initial learning rate was 0.001, and it was halved after every 25 epochs over the training process. During training, accuracy and loss were calculated based on Dice. At the end of each epoch the actual model was evaluated, and the final model was selected based on the validation loss.

Separate model was trained for each (axial, coronal, sagittal) orientation. In case of paired organs, both left and right structures were included in the positive samples to increase the sagittal model's accuracy. For the two largest structures (brain and body), which were partially covered in the input images, only the 2D axial model was trained. In these cases, the input resolution was equal to the original 512x512, the model architecture included 2 more (6 in total) pooling layers, and the model was trained for 30 epochs.

Although the accuracy of neither 2D model is outstanding (except for the body and brain segmentation), the combination of the 3 model outputs is a good basis for the localization of the organ. After applying each model (slice-by-slice) to a 3D volume, the 3 predictions are combined in the following way. First, the predictions were binarized. Then, those voxels were taken, where at least 2 of the 3 models predicted the organ. Finally, the largest connected component was taken. This combination of 2D models is referred to as fused 2D model in the rest of the paper.

2.4 3D Model with the Fused 2D Localization

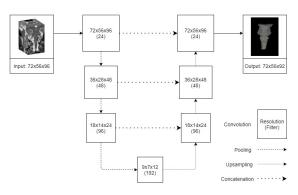

Figure 4: Architecture of the 3D segmentation model. The input resolution varies by organ. The size of brainstem's bounding box was used as an example.

The main advantage of the bounding box localization for the 3D models is to speed up the training process and increase the segmentation accuracy. The size of the bounding box (encompasses the to-be-segmented organ) was pre-defined and calculated based on the whole training dataset. The centre of the bounding box was computed from the gold standard during the training, and it was computed from the fused 2D model during the inferencing.

During the training of the 3D model, the bounding box of the organ is cut from the preprocessed image and fed into the CNN, thus the input of the network is considerably smaller than the original resolution (256x256x256). To account for possible inaccuracies of the fused 2D model, the centre of the bounding box was shifted with a random 3D vector before cutting (using enough safety margin to include all voxels of the organ) as an augmentation. In contrast to the 2D model training, the histogram-based intensity normalization as well as the additional mean/std normalization was applied only to the bounding box instead of the whole scan.

The architecture of the 3D model (shown in Figure 4) is created by changing the 2D model's architecture to accommodate the 3D input. The 2D layers are replaced with 3D layers (convolution, pooling, upsampling). The number of pooling layers is decreased to 3 (using 2x2x2 pool size). The convolutional layers use 3x3x3 kernel size. The number of filters was increased to 24 at the input resolution (and doubled after each pooling layer).

The 3D model was trained for 100 epochs. In each epoch all training samples were used. The batch size was reduced to 4 due to the increased memory needs of the network. The same (Adam) optimizer and flat (0.001) learning rate was used with best model

selection based on validation loss. Training and validation loss were defined with the Dice metric.

Separate 3D models were trained for each OAR. During model inferencing the centre of bounding box was calculated automatically (note that the size is an organ specific constant) by taking the centre of the bounding box of nonzero pixels in the result of the fused 2D model.

2.5 Postprocessing

The prediction of the models was binarized using 0.5 threshold and resized to the original resolution. Additional postprocessing was applied to body and brain segmentations that involved filling the holes and taking the largest connected component.

2.6 Evaluation

For each organ, all models (2D axial, 2D coronal, 2D sagittal, fused 2D, 3D) were quantitatively evaluated using the AAPM test set. Furthermore, the 3D models were (qualitatively and quantitatively) evaluated on the private cases. The following subsections describe the evaluation methods.

2.6.1 Quantitative Evaluation

The segmentation results were compared with the gold standard using Dice, and Surface Dice metrics.

The Dice similarity coefficient is the most commonly used metric in validating medical image segmentations by direct comparison between automatic and manual segmentations. the formula for calculating Dice is the following:

$$Dice = 2 \times \frac{|X \cap Y|}{|X| + |Y|'}$$
(5)

where |X| and |Y| are the number of voxels in the automatic and manual segmentations, respectively and $|X \cap Y|$ is the number of overlapping voxels between the two segmentations.

The limitation of this metric is that it weights all inappropriately segmented voxels equally and independently of their distance from the surface. Thus, when comparing two segmentations, assessing how well the surfaces of the contours are aligned can provide useful information about the segmentation accuracy. Surface Dice measures deviations in border placement by computing the closest distances between all surface points on one segmentation relative to the surface Dice value represents the percentage of surface points that lies within a defined tolerance (as tolerance we used 1 and 2 mm).

To be able to compare the quantitative results to the state-of-the-art, mean distance (MD) between manual and automatic segmentation (X and Y, respectively) is defined as follow:

$$MD(X,Y) = \frac{1}{|X| + |Y|} \left(\sum_{x \in X} \inf_{y \in Y} d(x,y) + \sum_{y \in Y} \inf_{x \in X} d(y,x) \right)$$
(6)

Where d is Euclidean distance.

2.6.2 Qualitative Evaluation

The segmentations were qualitatively evaluated on the private dataset by a radiation oncologist to assess the usability of the segmented contours for radiotherapy treatment planning (RTP). Each segmentation result was classified into one of the following 4 categories:

- 1. The contour is missing, or it can be used for RTP after major corrections that would take similar time as re-contouring.
- 2. The contour can be used for RTP after some corrections that would take less time than recontouring.
- 3. The contour can be used for RTP after minor corrections that would take significantly less time than re-contouring.
- 4. The contour can be used for RTP without any corrections.

2.7 Implementation Details

The deep learning training and inferencing frameworks were implemented using Keras 2.3 with Tensorflow 2.1 backend in Python 3.6 platform. The 2D and 3D models were trained and tested on an HP Z440 workstation with 32 GB RAM, 12 core, 3.6 GHz CPU and GTX 1080, 8 GB RAM, 2560 CUDA cores GPU.

3 RESULTS

3.1 Evaluation on AAPM Dataset

Figure 5 demonstrates the best and the worst 3D results for all anatomy structures from the 5 test cases of AAPM dataset. In the images the gold standard is represented with red overlay, while the model prediction is shown with green outline. All results are displayed in the axial views.

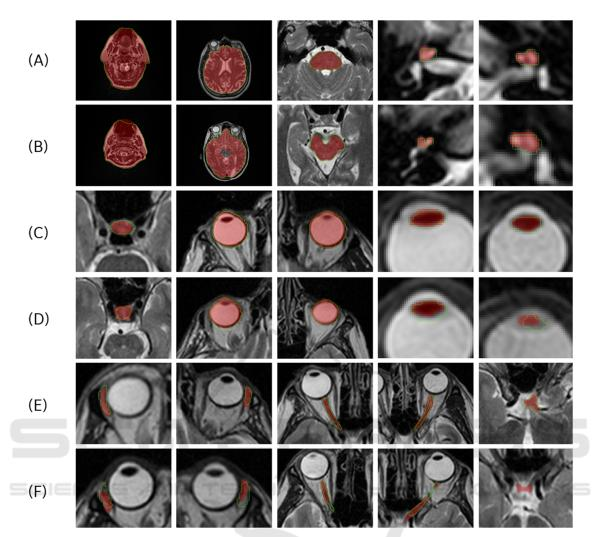

Figure 5: The best ((A), (C) and (E)) and worst ((B), (D) and (F)) segmentation results in the axial direction for the 15 OARs ((A) and (B) shows body, brain, brainstem, right and left cochlea, (c) and (D) shows the pituitary gland, right and left eyeball, right and left lens, (E) and (F) shows right and left lacrimal gland, right and left optic nerve and chiasm). The predicted result is depicted in green, and the gold standard is shown as a red overlay.

Table 2 demonstrates the Dice metric reflecting the overall accuracy of the models and the Surface Dice metric, which provides the surface accuracy within a tolerated distance. The paired organs were trained and tested separately (left and right part) except for the 2D sagittal model, where both left and right parts were used since location information is not included in sagittal images (note that different accuracy of the left and right sagittal models is due to randomization during model training). According to the 2D results the accuracy of the models is similar, and none of them is significantly better than the other. It is remarkable that the fused 2D model outperforms most of the 2D models. The 3D model has an overall outstanding performance compared to the other models, except for the chiasm and the cochlea (R)

structures where the 3D model was only the second best based on Dice accuracy.

3.2 Evaluation on Private Dataset

3.2.1 Qualitative Evaluation on the Private Database

The proposed method was qualitatively evaluated on the set of 24 T2-weighted MR images of the private database for the 15 OAR structures. The results are summarized in Table 3. Our models were able to provide useful contour (i.e. rating ≥ 2) for 92% of the segmentation tasks, and only 8% of the contours was useless (including a few failed segmentations indicated as bold numbers in the table).

			Dice (%))			Surface	Dice (%) (1 mm)			Surface	Dice (%)) (2 mm)	
	2D ax.	2D cor.	2D sag.	F. 2D	3D	2D ax.	2D cor.	2D sag.	F. 2D	3D	2D ax.	2D cor.	2D sag.	F. 2D	3D
body	99.4	-	-	-	-	98.1	-	-	-	-	99.4	-	-	-	-
brain	97.8	-	-	-	-	94.5	-	-	-	-	97.5	-	-	-	-
BS	89.9	89.8	88.8	90.9	92.1	90.8	88.5	88.4	91.7	97.0	96.5	95.3	95.0	97.0	97.8
chiasm	63.5	56.9	54.3	62.6	59.2	86.0	81.8	84.9	87.5	91.9	89.3	87.6	89.8	91.9	93.5
co. (L)	62.8	65.7	67.5	72.9	82.3	90.7	85.8	86.1	94.9	97.3	95.0	88.8	89.0	97.3	100.0
co. (R)	61.9	60.7	63.1	76.2	72.1	95.1	74.1	80.4	98.0	99.9	98.9	76.3	82.7	99.9	99.8
eye (L)	92.6	89.1	93.7	93.7	93.9	98.9	92.0	98.0	98.7	99.7	99.7	97.0	99.3	99.7	100.0
eye (R)	92.3	93.7	93.5	94.2	94.6	96.8	98.3	98.0	99.2	99.9	98.5	99.8	99.0	99.9	100.0
lac. (L)	56.4	50.8	43.1	53.8	59.9	77.1	68.1	60.0	70.8	83.8	89.4	83.4	73.6	83.8	91.7
lac. (R)	44.8	49.5	49.1	50.3	57.5	70.5	66.7	64.7	71.0	83.9	84.2	79.9	75.5	83.9	88.7
lens (L)	74.2	75.5	74.5	77.7	79.7	93.6	96.3	98.0	98.3	99.4	97.3	98.1	99.7	99.4	99.9
lens (R)	75.6	73.6	75.0	76.9	81.5	96.1	95.0	97.5	97.3	99.5	99.0	97.6	99.3	99.5	99.7
ON (L)	68.1	61.3	66.0	71.6	73.7	88.4	82.0	87.9	89.8	93.9	93.4	88.1	93.0	93.9	95.8
ON (R)	65.7	63.9	65.5	69.3	71.5	88.7	84.7	87.2	89.1	92.5	93.7	90.0	91.7	92.5	95.7
pituit.	59.4	63.0	67.8	69.2	73.2	75.4	85.0	87.2	87.8	93.7	87.8	91.3	93.0	93.7	94.9

Table 2: 2D (axial (ax.), coronal (cor.), sagittal (sag.)), Fused 2D (F. 2D) and 3D model accuracy for 5 test cases of the public dataset. (BS: brainstem, co.: cochlea, lac.:lacrimal gland, ON: optic nerve, pituit.:pituitary gland).

3.2.2 Quantitative Evaluation on the Private Database

The models were also evaluated quantitatively on 5 annotated MR scans from the private database. The summarized results of the 3D models are found in Table 4 and Table 5. Compared to the results on the AAPM test examples, the accuracy metrics are somewhat lower. The models were able to provide contour for all organs on each scan, except for Exam 14, where the proposed method for left lens failed and segmented the right lens (more details in discussion).

3.3 Training and Segmentation Efficiency

In this study, the training of a 2D model took 10-20 minutes (per image orientation) except for body and brain, where it took several hours. The training of the

3D model took ~10 minutes per organ. Note that during training no online augmentation was applied to the images in addition to the random shift of the bounding box. The average segmentation time (using GPU) including the preprocessing, inferencing of three 2D models, the computation of the bounding box, and the inferencing of the 3D model, and the post-processing took 30 seconds per organ per case.

4 DISCUSSION

Based on the quantitative evaluation metrics in Table 2 and Table 4, the average Dice score of the 3D and 2D axial models (for body and brain segmentation) indicates that the proposed method was able to segment the large anatomical structures with higher than 90% Dice score on the AAPM dataset. However, Dice metric was generally considerably lower for

	Sequence (MFS)	body	brain	BS	pituit.	cochl. left	cochl. right	chiasm	ON left	ON right	eye left	eye right	lacr. left	lacr. right	lens left	lens right	Mean
Exam 1	PROP (1.5T)	4	3	3	3	3	3	2	3	2	4	4	4	4	4	4	3.3
Exam 2	PROP (1.5T)	4	3	3	2	3	3	2	2	2	4	4	4	3	4	4	3.1
Exam 3	PROP (1.5T)	2	2	3	3	3	4	3	1	1	3	3	3	1	4	4	2.7
Exam 4	PROP (1.5T)	2	3	3	3	3	3	2	1	1	3	3	4	4	1	1	2.5
Exam 5	PROP (1.5T)	4	2	3	2	4	4	1	1	1	4	4	4	4	3	4	3.0
Exam 6	PROP (1.5T)	2	2	3	2	3	3	2	3	2	4	4	3	3	1	4	2.7
Exam 7	CUBE (3T)	2	1	2	1	3	3	2	2	2	3	3	3	3	4	3	2.5
Exam 8	CUBE (1.5T)	3	2	3	3	3	3	2	1	1	4	3	4	4	3	3	2.8
E O	CUBE (3T)	4	2	3	2	3	3	2	2	2	3	3	3	4	3	2	2.7
Exam 9	FRFSE (3T)	3	3	3	2	2	2	3	2	2	3	3	3	3	3	3	2.7
F 10	PROP (3T)	4	2	3	2	4	4	2	3	3	3	3	3	1	4	4	3.0
Exam 10	FRFSE (3T)	3	2	4	2	3	3	2	3	3	3	3	3	4	4	3	3.0
F 11	CUBE (1.5T)	3	3	2	3	3	3	1	1	1	4	4	3	3	3	3	2.7
Exam 11	PROP (1.5T)	4	2	4	2	3	3	2	2	2	3	3	3	3	3	3	2.8
F 12	CUBE (1.5T)	3	2	3	- 3	2	3	2	2	2	3	4	4	4	3	3	2.9
Exam 12	PROP (1.5T)	4	2	3	3	4	4	2	3	4	3	4	3	4	3	4	3.3
	CUBE (3T)	3	2	3	2	3	3	2	2	2	3	4	4	4	3	4	2.9
Exam 13	PROP (3T)	4	2	3	3	2	4	3	2	2	3	3	3	3	3	3	2.9
	FRFSE (3T)	3	3	3	3	3	4	2	3	2	3	3	3	4	3	4	3.1
F 14	CUBE (1.5T)	2	2	3	2	3	3	2	1	2	3	3	3	3	1	3	2.4
Exam 14	PROP (1.5T)	4	3	4	1	3	3	3	2	3	4	3	3	3	1	4	2.9
Exam 15	CUBE (1.5T)	3	2	3	2	3	3	2	1	1	3	3	1	1	3	3	2.3
	PROP (3T)	4	2	3	2	3	3	2	2	2	3	3	3	4	4	4	2.9
Exam 16	FRFSE (3T)	3	1	3	3	3	3	2	2	2	3	3	4	4	3	2	2.7
	Mean	3.2	2.2	3.0	2.3	3.0	3.2	2.1	2.0	2.0	3.3	3.3	3.3	3.3	3.0	3.3	

Table 3: Qualitative evaluation of the private database by a radiation oncologist (MFS: Magnetic Field Strength, BS: brainstem, pituit.: pituitary gland, cochl.: cochlea, ON: optic nerve, lacr.:lacrimal gland, PROP: Axial Propeller sequence) – Bold numbers indicate the cases where the proposed method failed to segment the given organ. The exams that were used for quantitative evaluation are highlighted in bold.

small structures (50-90%), where a slight mismatch (that might be clinically irrelevant in terms of their effect on radiotherapy treatment) can decrease the accuracy significantly. The average Surface Dice in Table 2 shows that at least 90% of segmented structures' surface was properly outlined within a defined tolerance of 2 mm, meaning that only a small fraction (maximum of 10%) of the surface needed to be corrected compared to the gold standard surface. These results indicate that the proposed method can accurately segment various structures in the head region.

Based on the qualitative evaluation on the private dataset in Table 3, the proposed method failed only on small organs, such as pituitary gland (1), optic nerves (3), lacrimal glands (3) and lenses (4). The reason behind this might be that their 2D models (trained on low number of positive slices) could not generalize well. Therefore, there was no overlap between any two of the 2D results when taking the majority vote. This resulted in an empty fused 2D result, and as a consequence, the bounding box for the 3D inferencing couldn't be generated. This can be

	Protocol	body	brain	BS	pituit.	cochl. left	cochl. right	chiasm	ON left	ON right	eye left			lacr. right			Mean
Exam 1	PROP	99.1	90.7	90.5	42.0	77.8	77.3	24.4	71.8	54.4	91.1	90.7	37.6	61.1	79.6	82.6	71.4
Exam 2	PROP	97.5	92.2	89.7	57.4	49.0	57.3	69.1	41.2	42.3	93.1	90.7	37.0	56.9	51.8	49.4	65.0
Exam 13	PROP	98.5	90.4	90.2	61.3	55.3	75.8	59.1	5.3	35.0	86.3	88.8	67.2	68.3	63.0	55.6	66.7
Exam 14	PROP	99.2	89.4	87.2	1.3	54.0	59.2	34.7	15.1	47.4	91.7	90.7	38.4	28.7	0.0	53.4	52.7
Exam 16	PROP	98.2	90.3	90.3	60.8	64.3	79.7	71.7	7.4	47.2	90.1	87.5	47.0	59.4	75.5	48.3	67.8
	Mean	98.5	90.6	89.6	44.6	60.1	69.8	51.8	28.2	45.2	90.5	89.7	45.4	54.9	54.0	57.9	

Table 4: Dice accuracy for 5 annotated case of private database. (BS: brainstem, pituit.: pituitary gland, cochl.: cochlea, ON: optic nerve, lacr.:lacrimal gland).

Table 5: Surface Dice (2 mm) accuracy for 5 annotated case of private database. (BS: brainstem, pituit.: pituitary gland, cochl.: cochlea, ON: optic nerve, lacr.:lacrimal gland).

	Protocol	body	brain	BS	pituit.	cochl. left	cochl. right	chiasm	ON left	ON right	eye left			lacr. right			Mean
Exam 1	PROP	99.4	81.4	91.4	96.0	95.1	99.6	92.2	95.2	84.9	100.0	99.1	79.5	95.5	98.9	99.2	93.8
Exam 2	PROP	98.6	81.4	96.4	96.5	79.6	86.5	96.1	75.0	91.9	99.9	99.2	76.0	88.5	90.0	87.7	89.6
Exam 13	PROP	98.6	77.5	96.0	92.5	97.4	91.0	81.6	22.6	72.0	99.1	99.5	90.9	88.1	92.1	86.2	85.7
Exam 14	PROP	99.0	75.2	87.9	20.5	97.0	99.1	84.5	49.4	88.7	99.4	98.5	84.0	80.4	0.0	86.9	76.7
Exam 16	PROP	96.7	89.3	96.6	92.0	93.9	98.1	96.3	27.0	82.0	99.3	99.2	73.6	94.1	98.7	94.2	88.7
	Mean	98.5	81.0	93.7	79.5	92.6	94.9	90.2	53.8	83.9	99.5	99.1	80.8	89.3	76.0	90.8	

later fixed by detecting these small structures in connection with a larger organ located nearby.

In some cases, the failed results were due to image properties that differed greatly from the training dataset. In case of the optic nerve segmentation, in two exams the low image quality resulted in poor visibility of optic nerves that would also have hampered the manual segmentation. An example is shown in Figure 6.(A). In exam 14, the left lens segmentation has failed since the structure was hardly visible in the preprocessed image (shown in Figure 6.(B) lower image). The left lens was barely observable in the original MR image (shown in Figure 6.(B) upper image), which might have caused its disappearance after preprocessing. Figure 7. shows a case, where the right lens was segmented instead of the left one. In this case the coronal model predicted only false positive voxels within the right lens and the sagittal model correctly segmented the right lens (as it learns on both, left and right structure), so the 2D model fusion involved the poorly segmented right lens voxels, thus the bounding box was cut on the wrong side. The lacrimal glands are usually distinguishable from the eye, but in two cases the lacrimal gland has disappeared into the surrounding

tissue, which led to the unsuccessful segmentation (shown in Figure 6.(C)).

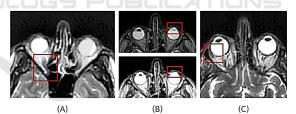

Figure 6: Examples for failed segmentation. (A) shows the optic nerve which the model failed to segment. (B) depicts the (upper) original and (lower) preprocessed MR image, where the left lens disappears after preprocessing. (C) represents the lacrimal gland which is barely distinguishable from the neighbouring tissues.

The qualitative evaluation shows that 92% of the models' results achieved 2 or above qualitative score, which means most of these segmentations were clinically useful and only 8% of the segmentations were classified into the first category which implies that they can't be utilized for radiotherapy planning.

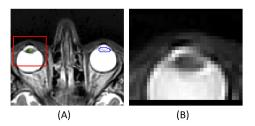

Figure 7: Faulty left lens segmentation. (A) Blue outline is the gold standard; green outline marks the fused 2D result. The red rectangle is the bounding box that is cut from the image. (B) The bounding box of the left lens encompasses the right lens due to the poor fused 2D result.

It is important to mention that the brain model was trained on images where the top of the head was missing (unlike most of the private cases), thus it was not capable of properly segmenting the brain above the ventricles. The qualitative evaluation did not, while the quantitative evaluation did take this area into account. Therefore, the average Dice score of the brain model decreased compared to the result on the AAPM test set significantly (from 97.8 to 90.6). The 2D brain model got an average of 2.2 qualitative score, which means that most of the time it is still useful for the radiotherapy planning, since the correction of the results would require less time than recontouring the whole organ. In the majority of the results, that were rated as 2, the brain model failed to differentiate between brainstem and brain tissues resulting in over-segmentation. This might be caused by the lack of spatial information due to only using a 2D model or due to the similar intensity of the upper slices of brainstem and the white matter (shown in Figure 8.(A)). Additionally, it was observed that in certain cases the caudal part of the brain was undersegmented. An example is presented in Figure 8.(B).

Although the 2D body model achieved relatively high mean qualitative (3.3 out of 4) and quantitative (Dice: 98.5) score on the private dataset, the radiation oncologist noticed some typical faults in the segmentation results during evaluation. Firstly, due to some artefacts, the mouth area appeared as blurred in the original MR image, and thus this part of the body was under-segmented (represented in Figure 9.(A)). The second observation was that, occasionally, the caudal and in few cases, the cranial parts of the contour were incomplete. An example of the undersegmentation of the caudal part is depicted in Figure 9.(B). These two might be the results of the additional preprocessing step for the body segmentation. However, if we omit this step from the segmentation process, large over-segmentation could occur around the body due to background noise.

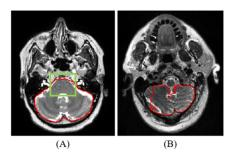

Figure 8: Segmentation faults of the brain model. Red contour shows the brain segmentation. (A) depicts that the brainstem (inside the green bounding box) is hardly distinguishable from the white matter. (B) represents the under-segmentation that occurred on the caudal part of the brain.

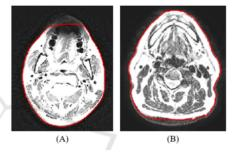

Figure 9: Segmentation faults of body model. Red contour shows the body segmentation. The images depict the undersegmentation of (A) mouth and (B) caudal part. The image intensity was changed to highlight the under-segmented parts that fade into the background.

Out of the results of the 3D models, the pituitary gland, optic nerves and chiasm got the lowest scores during both the qualitative and quantitative evaluation. These organs are the most difficult to segment as they are small structures, only appearing in 2-5 slices and their visibility is dependent on MR image parameter settings. In case of chiasm, if the image has been acquired with an appropriate angle, it is visible in 1-3 slices as an X-shaped structure, slightly darker than its neighbouring tissues. However, if the angle is different, the chiasm becomes too fragmented, and hard to distinguish from the surrounding brain matter. An example of an oversegmented chiasm is shown in Figure 10.(A). With regard to the optic nerves, in some cases they were not clearly defined, and hard to distinguish from the surrounding tissue. Such small structures are hard to segment on scans with relatively large slice thicknesses (3 mm or above), like the ones in the private dataset. Consequently, this structure is typically under-segmented (Figure 10.(B)). Additionally, optic nerves can be hard to segment, since they might consist of separate disconnected components on the image slices, as a result of the slight curvature of the organ. The pituitary gland is usually easy to contour, since it is a little orb situated under the chiasmatic cross. However, the pituitary gland is often inhomogeneous, thus the results can be under-segmented. A poorly detected pituitary gland is depicted in Figure 10.(C).

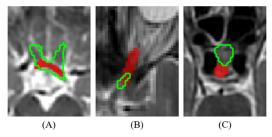

Figure 10: Examples of segmentation faults of the proposed method that achieved the lowest Dice scores. Gold standard is shown as red overlay, the prediction of the 3D model is marked with green outline (A) depicts an over-segmented chiasm. (B) shows an example of an under-segmented optic nerve. (C) The 3D model was unable to localize the pituitary gland inside the bounding box.

Table 6: Comparison of state-of-the-art Dice (%) and mean distance (MD) (mm) results. (BS: brainstem, ONC: optic nerves and chiasm, pitu.: pituitary gland). Under proposed method, the metrics calculated for the AAPM test set are shown.

s	Orasanu et al. (2018)		arski et al. 2019)	Chen et al. (2019)		posed thod
	MD	Dice	MD	Dice	Dice	MD
brain		96.8	0.08		97.8	0.78
BS	0.56	88.6	0.26	90.6	92.1	0.62
ONC	0.80	67.4	0.48	75.7	65.9	0.61
eye	0.53	89.6	0.11	94.2	94.3	0.28
lens	0.67		0.63	58.8	80.6	0.22
pitu.		58.0	0.69		73.2	0.43

To the best of our knowledge, there are only three prior publications on deep-learning-based OAR segmentation of the head from MR images ((Orasanu et al., 2018), (Mlynarski et al., 2019) and (Chen et al., 2019)) that reported Dice and/or mean distance (MD) results (Mlynarski et al., 2019). To be able to compare the results, the paired organs' and optic nerves' and chiasm's quantitative results were averaged and an additional metric, the mean distance results were calculated. Based on Table 6, the proposed method outperforms the state-of-the art Dice scores for most structures, while our mean distance results are comparable to the state-of-the-art. However, the comparison is difficult due to different datasets. Orasanu et al. validated their results on 16 T2weighted MR images using 5-fold cross-validation, Mlynarski et al. reported cross-validated results on a dataset including 44 contrast-enhanced T1-weighted MR images, Chen et al. used a dataset of 80 T1weighted MR images from which 20 was used during testing, while in this work, a maximum of 26 T2weighted image were available for training.

The advantages of the proposed approach over the standard 2D or 3D UNET solutions are the robust localization that is based on more 2D models, and the precise 3D segmentation that is efficient to train and infer due to the reduced 3D domain. The disadvantages are the need for maintaining more models and the limited capability of segmenting organs which are partially covered in the image.

5 CONCLUSION

In this paper, the segmentation of 15 head structures was presented using the well-known deep-learning architectures. Separate 2D models were trained to segment various structures on axial, coronal, and sagittal slices of MR images. For the body and brain, a 2D axial model alone could provide accurate 3D segmentation. For the other (smaller) organs, the combination of the 2D models was used for accurate localization of the organ's bounding box that was accurately segmented with a 3D model.

The proposed models were trained on a public dataset and evaluated on both public and private image database. Based on the quantitative results, the presented approach was able to provide precise segmentation of various structures in the head region despite the limited size of the training database (maximum of 26 data from the AAPM dataset) and different challenges introduced by the private database (in particular, different MR parameter settings such as larger slice thickness, no head fixation as in the AAPM dataset thus more artifact is present). The qualitative evaluation given by a radiation oncologist on the set of 24 MR images of the private dataset demonstrated that the majority (92%) of the segmentations were found clinically useful for radiation therapy treatment planning. It also showed that the proposed method was not sensitive to different T2 sequences, which indicates its ability to generalize. The presented approach demonstrates competitive performance compared to the prior stateof-the art in terms of Dice scores and mean distance.

In the future, we aim to improve organ models to segment structures more accurately by increasing the training dataset and utilizing more augmentations during training. Furthermore, to decrease the inferencing time, we intend to develop a multiclass segmentation method based on the proposed approach, which can also improve the robustness of the localization. Finally, the presented approach can be extended to other organs in the neck region.

ACKNOWLEDGEMENT

This research is part of the Deep MR-only Radiation Therapy activity (project numbers: 19037, 20648) that has received funding from EIT Health. EIT Health is supported by the European Institute of Innovation and Technology (EIT), a body of the European Union receives support from the European Union's Horizon 2020 Research and innovation programme.

REFERENCES

- Akagunduz, O. O., Yilmaz, S. G., Yalman, D., Yuce, B., Biler, E. D., Afrashi, F., and Esassolak, M. (2017). Evaluation of the Radiation Dose–Volume Effects of Optic Nerves and Chiasm by Psychophysical, Electrophysiologic Tests, and Optical Coherence Tomography in Nasopharyngeal Carcinoma. *Technology in cancer research & treatment 16.6* (2017), 16(6), 969-977.
- Brouwer, C. L., Steenbakkers, R. J., Bourhis, J., Budach, W., Grau, C., Grégoire, V., . . . Langendijk, J. A. (2015). CT-based delineation of organs at risk in the head and neck region: DAHANCA, EORTC, GORTEC, HKNPCSG, NCIC CTG, NCRI, NRG Oncology and TROG consensus guidelines. *Radiotherapy and Oncology*, 117(1), 83-90.
- Cardenas, C. E., Mohamed, A. S., Sharp, G., Gooding, M., Veeraraghavan, H., and Yang, J. (2019). Data from AAPM RT-MAC Grand Challenge 2019. The Cancer Imaging doi:https://doi.org/10.7937/tcia.2019.bcfjqfqb
- Chen, H., Lu, W., Chen, M., Zhou, L., Timmerman, R., Tu, D., . . Gu, X. (2019). A recursive ensemble organ segmentation (REOS) framework: application in brain radiotherapy. *Physics in Medicine & Biology*, 2, 64.
- Chlebus, G., Meine, H., Thoduka, S., Abolmaali, N., van Ginneken, B., Hahn, H. K., and Schenk, A. (2019). Reducing inter-observer variability and interaction time of MR liver volumetry by combining automatic CNNbased liver segmentation and manual corrections. *PloS one*, 14(5), e0217228.
- Çiçek, Ö., Abdulkadir, A., Lienkamp, S. S., Brox, T., and Ronneberger, O. (2016). 3D U-Net: learning dense volumetric segmentation from sparse annotation.

International conference on medical image computing and computer-assisted intervention, 424-432.

- Clark, K., Vendt, B., Smith, K., Freymann, J., Kirby, J., Koppel, P., Prior, F. (2013). The Cancer Imaging Archive (TCIA): Maintaining and Operating a Public Information Repository, Journal of Digital Imaging. *Journal of digital imaging*, 26(6), 1045-1057. https://doi.org/10.1007/s10278-013-9622-7.
- Lei, Y., Zhou, J., Dong, X., Wang, T., Mao, H., McDonald, M., Yang, X. (2020). Multi-organ segmentation in head and neck MRI using U-Faster-RCNN. In *Medical Imaging 2020: Image Processing*. International Society for Optics and Photonics.
- Mlynarski, P., Delingette, H., Alghamdi, H., Bondiau, P.-Y., and Ayache, N. (2019). Anatomically Consistent Segmentation of Organs at Risk in MRI with Convolutional Neural Networks. arXiv preprint arXiv:1907.02003.
- Orasanu, E., Brosch, T., Glide-Hurst, C., and Renisch, S. (2018). Organ-at-risk segmentation in brain MRI using model-based segmentation: benefits of deep learningbased boundary detectors. *International Workshop on Shape in Medical Imaging, Springer*(Cham), 291-299.
- Ronneberger, O., Fischer, P., and Brox, T. (2015). U-net: Convolutional networks for biomedical image segmentation. *International Conference on Medical image computing and computer-assisted intervention.*
- Tong, N., Gou, S., Yang, S., Ruan, D., and Sheng, K. (2018). Fully automatic multi-organ segmentation for head and neck cancerradiotherapy using shape representation model constrained fullyconvolutional neural networks. *Medical physics*, 45(10), 4558-4567.
- Wang, Y., Zhao, L., Wang, M., and Song, Z. (2019). Organ at risk segmentation in head and neck ct images using a two-stage segmentation framework based on 3D U-Net. *IEEE Access* 7, 144591-144602.
- Wiesinger, F., Bylund, M., Yang, J., Kaushik, S., Shanbhag, D., Ahn, S., Cozzini, C. (2018). Zero TEbased pseudo-CT image conversion in the head and its application in PET/MR attenuation correction and MRguided radiation therapy planning. *Magnetic Resonance in Medicine*, 80(4), 1440-1451.