Protective Effect of Neem (Azadirachta Indica) Leaf Extract on Liver of Trypanosoma evansi Infected Rats (Rattus norvegicus)

Yudha Fahrimal¹, Dwina Aliza², Ayu Dwi Fitriani¹, Erina³, Al Azhar^{4*}

¹Laboratory of Parasitology, Veterinary Faculty, Syiah Kuala University, Banda Aceh, Indonesia ²Laboratory of Pathology, Veterinary Faculty, Syiah Kuala University, Banda Aceh, Indonesia ³Laboratory of Microbiology, Veterinary Faculty, Syiah Kuala University, Banda Aceh, Indonesia ⁴Laboratory of Biochemistry, Veterinary Faculty, Syiah Kuala University, Banda Aceh, Indonesia

Key word: Rat liver, Trypanosoma evansi, Azadirachta indica, anti-trypanosomal drugs.

Abstract: Animal trypanosomiasis is still a devastating disease of both domestic and wild animals around the world. Control of surra is greatly depending on chemotherapy. The aim of this research was to observe histological changes in the liver of *T.evansi* infected rats treated with different concentrations of neem (Azadirachta indica) leaf extract. Samples used were livers collected from 24 male Wistar rats randomly divided into 6 treatment groups with 4 replications each. Negative control (K_0) was rats given distilled water only; positive control (K1) was rats infected with T.evansi 5x104; K2, K3, K4, and K5 were rats infected with T. evansi 5x10⁴ and administered with neem leaf extract 50, 100, 400, and 800 mg/kg body weight (BW) per oral for 3 consecutive days, respectively. On day 4, all rats were sacrificed by ether euthanation for liver collection. Livers obtained were histopathologically processed using standard hematoxylin-eosin staining and microscopically observed. Histological changes in the liver of rats in all treatment groups were as the following. Normal hepatocytes were K₀63.65, K₁27.25, K₂ 15.15, K₃ 12.90, K₄ 20.30, and K₅ 24.85.Haemorrhagic hepatocytes were K₀ 0.00, K₁ 15.60, K₂ 10.60, K₃ 17.75, K₄ 6.30 and K₅ 9.05. Hyperemic hepatocytes were K₀ 0.00, K₁ 2.35, K₂ 3.70, K₃ 3.25, K42.25 and K52.25. Infiltration of inflamation cells were K00.00, K12.75, K23.90, K314.65, K42.55, and K5 2.70. Hepatocyte degeneration was K0 0.00, K1 6.30, K2 6.95, K3 10.15, K4 4.15, and and K5 1.00. Necrotic hepatocytes were K_0 1.55, K_1 32.20, K_2 43.80, K_3 45.00, K_4 31.25, and K_5 34.20. Neem leaf extract at the dose of 800 mg/kg BW was the best in preventing liver damages caused by T. evansi infection in rats.

1. INTRODUCTION

Surra is caused by *T. evansi* and still becomes a problem for animal health (Luckins, 1996). Bad impacts caused by *T. evansi* in infected animals include reduced weight, low reproduction, immunosupression and mortality. According to Damayanti *et al.* (1994), in buffalo *T. evansi* attacks many organs such as brain, kidney, spleen, pulmo, and liver. *T. evansi* infection causes necrosis of hepatocytes in the *Kiernan* triangle, *sentroperilobulary* lipid degeneration, enlarged sinusoid, and infiltration of polymorphonuclear cells (PMN) around centralis vein (Lazuardi, 2008).

Control of trypanosomiasisis dependent upon synthetic medicines such as suramin, diminazene, isomedium, quinapyramine, and cymelarsan. Several *T. evansi* strains resistant to antitrypanosomal drugs are reported in Vietnam (Stevenson *et al.*, 2000). Most *T. evansi* isolates stored at the Tissue Culture Collection of Veterinary Research Central Agency of Bogor are resistant to isometamedium and diminazen aceturate (Sukanto *et al.*, 1988). Therefore, it is necessary to search for new medicine to anticipate the resistance of *T. evansi* isolates to the currently available antitrypanosoma. The use of plants extract containing phytochemicals have a variety of beneficial biologic effects could provide alternatives.

One of plants extensively investigated its medicinal benefits is neem (*Azadirachta indica*). This plant has been known by people as a medicinal plant that has broad spectrum biological activities such as antipyretic, analgesic, antifungal, mosquito repellant, antiinflamasion, antiparasite, antiinsect, and larvasidal as well as anticancer, antoeczema, and antimalaria (Biswas *et al.*, 2002; Wahyuningsih *et al.*, 2002).

According to Syarmalina and Laksmitawati (2005), phytochemical contents of neem leaves

172

Fahrimal, Y., Aliza, D., Fitriani, A., Erina, . and Azhar, A.

In Proceedings of the 2nd Syiah Kuala International Conference on Medicine and Health Sciences (SKIC-MHS 2018), pages 172-177 ISBN: 978-989-758-438-1

Copyright © 2020 by SCITEPRESS - Science and Technology Publications, Lda. All rights reserved

Protective Effect of Neem (Azadirachta Indica) Leaf Extract on Liver of Trypanosoma evansi Infected Rats (Rattus norvegicus). DOI: 10.5220/0008788401720177

include *azadirachtin, paraisin, alkaloid,* and volatile oil containing sulfides. Neem leaves also contain 4 natural compounds that have pesticidal properties namely *azadichtin, salanin, meliatriol,* and *nimbin* (Subiyakto, 2009).

In the previous article we have showed that neem leaves extract 800 mg/bw inhibit the growth of *T. evansi* upto 80.5% in rats (*Rattus norvegicus*) (Fahrimal *et al.* 2017). Effect of neem leaf extract administration on the liver of *T. evansi* infected rats is presented this article.

2. MATERIALS AND METHODS

Trypanosoma evansi isolates used were the collection of the Parasitological Laboratory of Veterinary Faculty of Syiah Kuala University. Experimental animals used were 24 rats randomly assigned into 6 treatment groups. Negative control (K0) and positive control (K1) were consecutively rats given aquadest and intraperioneally infected with *T. evansi* $5x10^4$. Group K2, K3, K4, and K5 were rats infected with *T. evansi* $5x10^4$ and administrated with neem leaf extract of 50, 100, 400,



and 800 mg/kgBW per oral for 3 days, respectively. On day 4 all rats were sacrified by ether euthanation for liver collection. Livers were put in 10% NBF solution (pH 6.5-7.5) and subjected for standard histopathological preparation using haematoxylin and eosin staining. The preparates were microscopically observed using a binocular microscope (*Olympus CX21, Japan*) with 400 and 1000 magnification and documented using a photo microscope (Olympus BX41, Japan). Data obtained were analyzed by ANOVA and Duncan test.

3. RESULTS AND DISCUSSION

Microscopic observation indicated that liver of *T. evansi* infected rats administrated with neem leaf extract ranged from 50-800 mg/kgBW showed haemorrhage, hyperemia, inflammation cells infiltration, degeneration, and necrosis (Figure 1). Results of statistical analysis of the observed histological parameters using Duncan test are presented in Table1.

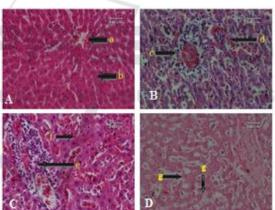

Figure 1. Histopatological profile of livers of control (A) and *T. evansi* infected (B-D) rats treated with with neem leaf extracts. a. Centralis vein, b. Normal hepatocytes c. Hyperemia, d. Haemorrhage, e. leukocyte infiltration, f. degeneration, and g. necrosis (HE, 400x).

Treatment	Parasitemia	Normal	Haemorrhage	Hyperemia	Leukocyte	Degeneration	Necros
	inhibition	Cell			Infiltration		is
	$(\%)^{*}$						
K0	0	63.65 ± 9.59^a	0.00 ± 0.00^{a}	$0.00\pm0.00^{\rm a}$	$0.00\pm0.00^{\rm a}$	$0.00\pm0.00^{\mathrm{a}}$	$1.55 \pm$
							0.82 a
K1	0	$27.25\pm7.32^{\rm b}$	9.30 ± 7.81^{bc}	$2.35\pm1.57^{\rm b}$	$2.75\pm2.17^{\mathrm{b}}$	$6.30\pm1.64^{\rm b}$	$32.30 \pm$
							10.47 ^b
K2	14.64	15.15 ±	10.60 ± 3.82^{b}	$3.70\pm1.55^{\rm b}$	$3.90\pm0.99^{\text{b}}$	$6.95\pm0.25^{\mathrm{b}}$	$43.80 \pm$
		4.87 ^{bc}					12.93 ^b
K3	23.78	$12.90 \pm 4.26^{\circ}$	17.75 ± 2.36°	$3,15 \pm 0.57^{b}$	4.75 ± 0.47^{b}	$10.15 \pm 1.60^{\circ}$	$45.00 \pm$
							10.35 ^b
K4	58.68	21.25 ± 2.45^{b}	6.30 ± 5.41^{b}	$2,25 \pm 0.68^{b}$	$2.55\pm0.41^{\rm b}$	1.07±0.50 ^d	$31.25 \pm$
							10.89 ^b
K5	80.50	20.00 ± 1.36^{b}	9.05 ± 3.10^{b}	$2,55 \pm 1.28^{b}$	$2.70\pm0.99^{\rm b}$	1.00 ± 0.71^{d}	32,55 ±
							3.59 ^b

Table 1. The changes in the livers of *T. evansi* infected rats treated with neem leaf extracts

* Fahrimal et al. (2017)

Note: Different notation a, b, c, and d shows significant difference (p<0.05) between treatment groups

K0: negative control (rats given aquadest)

K1: positive control (rats infected by *T. evansi*)

K2: T. evansi infected rats given neem leaf extract 50 mg/kgBW

K3: T. evansi infected rats given neem leaf extract 100 mg/kgBW

K4: T. evansi infected rats given neem leaf extract 400 mg/kgBW

K5: *T. evansi* infected rats given neem leaf extract 800 mg/kgBW

Data in Table 1 shows that in addition to had no hemorrhage, hyperemia and leukocyte infiltration, the rats in the K0 (negative control) had the highest numbers of normal hepatocytes and the lowest necrosis compared to T. evansi infected rats, either untreated (positive control K1) or treated with different doses of neem leaves extracts (K2, K3, K4 and K5). Infection of T. evansi (K1) significantly reduced the numbers of normal hepatocytes and resulted in moderate hemorrhage, hyperemia, leukocyte infiltration, lipid degeneration and necrosis. The administration of neem leaves extract ranged from 50-100 mg/kgBW could not protect liver of rats from negative effects of T. evansi infection, as shown by increased degree of hemoraghe, hyperemia, leukocyte infiltration, lipid degeneration and necrosis. Neem leaves extracts 400 and 800 mg/kg BMW, on the other hands, had protective effects on the liver of T. evansi infected rats, as indicated by higher numbers of normal hepatocytes, reduced hemoraghe, hyperemia, leukocyte infiltration and necrosis. These findings are in agreement with those reported by Astuti et al. (2012) that T. evansi infection causes hepatocytes necrosis, lipid and hydrophic degeneration, pycnosis, light kariolysis, and hyperemia in mice. Other studies in T. evansi infected goats also found various damages in the livers such as hepatocytes necrosis (Lazuardi, 2008; Shehuet al., 2006), sentroperilobulary lipid degeneration and PMN infiltration around centralis vein (Lazuardi, 2008).

Reduced normal hepatocytes in T. evansi infected rats are predicted caused by the deleterious effects of the high prevalence of the parasite on the tissues. Destruction at hepatocyte structure might increase migration of phagocyted inflammation cells and macrophages travel in blood vessels to damage tissues. Inflamation cells and macrophages produce free radicals that could result in cellular damages. During inflamation occurs proliferation of Kupffer cells and leukocytes increase, causing the increase of macrophages (Contranet al., 1994). Studies in buffalo showed that T. evansi infection is not only caused congestion, intralesional trypanosomes in blood vessel and extramedullary hematopoiesis in the liver but also non specific lesions - edema, congestion and hemosiderosis - in the lungs (Verdillo et al., 2012).

Among factors contribute to this bad impact of *T.evansi* in animals are its capability to produces hemolysins, toxic compounds that might lyse erythrocytes (Mbaya *et al*, 2012). Here, erythrocytes, platelets and reticulocytes adhere to the surface of trypanosome surfaces via sialic acid receptors leading to damages to erythrocyte cell (Shehu *et al.*, 2006). This is because several areas of discontinuity occur along the surface of erythrocyte membranes where they adhere to the trypanosomes (Mbaya *et al*, 2012).

Haemorrhagioccurred in liver of *T. evansi* infected rats was also reported by Bal *et al.* (2012). This condition was assumed caused by the high prevalence of *T. evansi* in the tissue, resulted in the change of membrane permeability of blood vessels. According to Widodo*et al.* (2012) torn or damage blood vessels due to high permeability of cell wall facilitated erythrocytes leakage out from blood vessels, a clinical condition known as haemorrhage. Mechanical damage to vascular endothelium has been reported when tissue-invading trypanosomes such as the *T. brucei* group penetrate tissues via the interstices (Anosa and Kaneko, 1983).

High infiltration of inflammation cells in the liver might be related to formation of new antigens by *T. evansi* to manipulate antibody of the host. Variable antigenic type (VAT) is the agent encodes variations of antigenic glycoproteins on the surface of *T. evansi* (Wang *et al.*, 2010). Every time *T. evansi* grows and develops inside host, it synthesizes new variant of VAT protein. Immune system of the host will adjust this change by creating new, apropriate antibody. This mechanism causes decreased immunity of the host, making it become vulnerable to secondary infections that in turn result in infiltration of inflammation cells (Wang *et al.*, 2010).

Degeneration is a sign of the initiation of cell damages from toxins and cells might lose their normal structure that lead to cell death (Assiam et al., 2014). Parenchimatous degeneration or albumin degeneration is the failure of oxidation causes accumulation of water inside the cells. As consequences transportation of proteins produced by ribosomes might be disturbed and cause swollen cells, cytoplasm turbidity, and granulated cytoplasm from protein sedimentation (Mitchell et al., 2008). Hydrofic degeneration is irreversible degeneration related to the accumulation of lipid and glycogens in the vacuoles containing water (Kasno, 2000). Lipid degeneration might occure in the condition of ischaemia, anaemia, and toxin as well as overconsumption of lipid and protein (Dannuri, 2009). Lipid degeneration is characterized by high proportion of lipid in cytoplasm that leads to the shift of nuclei to the egde of cell and enlarged sinusoid, and cell necrosis (Oktavianti et al., 2005).

Number of degenerated cells might reduce if cell become necrosis from toxic effect of high doses of neem extract given. Amalina (2009) explains that higher concentration of chemicals generally causes higher toxicity responses. Necrosis is the death of cells or tissues in the living organisms characterized by smaller, more solid nuclei, folded chromatin and reticular fibrous and eusinophilic/kariolysis cells (Kasno, 2000) (Figure 1).

Administration of neem leaf extracts in T. evansi infected rat seems efective in K5 (dose 800 mg/kgBW) where all observed parameters were better although smaller than those in negative control (K0). Increased numbers of normal hepatocyte might be caused by bioactive compounds that are able to kill or at least inhibit the growth of *T*. evansi or to reduce vulnerable effect of toxins produced by the parasite. Choudhary et al. (2014) argued that phytochemical analysis indicated that neem leaf extract contains glycosides, tannin, flavonoids, and saponin that might function as hepatoprotectant. Sonyafitri (2006) added that azadirachtin (C₃₅H₄₄O₁₆) is the most active compound in neem leaf extract. This limonoid (triterpenoid) inhibits the growth and development of T. evansi (Nzelibe et al., 2013).

In addition to azadirachtin, neem leaf extract contain alkaloid, terpenoid, quinolide, and phenolic compounds might act as antiprotozoa (Karira et al., 2004). Flavonoid dan terpenoid are are chemicals inhibit the growth and development of T. evansi (Eliawardani, 2015). Choudhary et al. (2014) have proven that secondary metabolics contained in neem leaf extract could reduce and repair alcoholic induced tissue damages. Result of K5 is also supported by results obtained by Kale et al. (2003) that neem leaf extract is able to repair tissue damages caused by medicines. This is because the extract contains chemicals function as hepatoprotective agent (Innih et al., 2014).

Beside hepatoprotective, neem leaf extract is also hepatotoxic when used in high doses (Kadiri et al., 1999). Hepatotoxisity is damage of liver caused by drugs use. According to Robbins et al. (2007) the occurrence of toxin accumulation causes the damage of liver and disrupt membrane permeability, osmotic homeostasis, enzyme and cofactor binding, which in turn disturb cellular work and function. Katsayal et al. (2008) added that neem leaf extract, if it was given in a very high dose (up to 2000 mg/kgBW) for 4 weeks, resulted in a numbers of toxicity effects in liver. These include infiltration of inflammation cells, increased Kupffer cells number, hepatocyte apoptosis and necrosis, and narrower blood vessels. Astuti et al. (2012) also reported that liver tissue of mice administrated with mindileaf extract 800 mg/kgBW and infected with T. evansi showed severe necrosis. Amalina (2009) suggested that higher concentrations of chemical result in stronger toxic effects. This is that causes the damage of liver

as indicated by lession affected the change of cellular function and structure.

4. CONCLUSION

Neem (*Azadirachta indica*) leaf extract 800 mg/kgBW resulted in the best inhibition on the damage of the liver of *Trypanosoma evansi* infected male rats (*Rattus norvegicus*) and inhibition of parasitemia than 50 and 100 mg/kgBW.

ACKNOWLEDEMENT

We would like to sincerely thank all people for their contribution in this research article. This research was partially funded by Syiah Kuala University under the scheme Penelitian professor with contract number: 288/UN11/SP/PNBP/2018.

REFERENCES

- Amalina, N. 2009. Acute toxicity test of Valerian (Valetiana officinalis) extract on the liver of Balb/C mice. Karya Scientific paper. Semarang: Medical Faculty of Diponegoro University, Semarang.
- Anosa, V.O.and Kaneko, J.J. 1983. Pathogenesis of *Trypanosoma brucei* infection in deer mice (*Peromyscus maniculatus*), light and electron microscopic studies on erythrocyte pathologic changes and phagocytosis, *American Journal* of Veterinary Research 44 (4): 645-651.
- Assiam, N., Setyawati, I., and Sudirga, S.K. 2014. Effect of dose and treatment duration of caliandra leaf (*Calliandra calothyrsusmeissn.*) on the histological structure of kidney in mice (*Mus musculus* L.). Jurnal Simbiosis. 2(2):236-246.
- Astuti, W.N.U.Rr., Rismawati, D., Hidayati, S. and Suntoro, H.S. 2012. The use of mindi (Melia azedarch L.) as antiparasit Trypanosoma evansi and its effect on the structure of hepatic and renal tissues in mice. Jurnal Kemajuan Terkini Penelitian Klaster Sains-Teknologi 291-309.
- Bal, S.M., Singla, D.L., Kumar, H., Vasudev, A., Gupta, K., and Juyal, D.P. 2012. Pathological studies on experimental *Trypanosoma evansi* infection in swiss albino mice. *Journal Parasitic Disease*. 36(2):260-264.

- Biswas, K. I., Dhatyopadhya, R.K., Bandyopadhya, U. 2002. Biological activities and medical properties of neem (*Azadirachta indica*). *Current Science*. 8(2):1336-1345.
- Choudhary, U., Augustine, B.B., Lahkar, M. and Mathew, A. 2014. Hepatoprotective effect of *Azadirachta indica* (neem) in alcohol-induced liver damage. *World Journal of Pharmaceutical Research* 3(4):1913-1925.
- Contran, R.S., Kumar, V., and Robbins, S.L. 1994. Robbin's Pathologic Basis of Disease, 5th ed. WB Saunders, Philadelphia.
- Damayanti, R., Graydon, R.J., and Ladd, P.W. 1994. The pathology of experimental *Trypanosoma evansi* infection in the Indonesian buffalo (*Bubalus bubalis*). Journal of Comparative Pathology. 110(2): 267-276.
- Dannuri, H. 2009. Analysis of alanin amino tranferase (ALAT), aspartate amino transferase (ASAT), blood urea, and liver histopathology of liver and kidney of *Sprague-Dawley* mice administrated with angklak. *Jurnal Teknologi dan Industri Pangan*. 20(1):1-9.
- Eliawardani. 2015. Activity test of Wedelia biflora leaf estract as antitrypanosoma in white rats (Rattus norvegicus). Jurnal Medika Veterinaria. 9(1):1-3.
- Fahrimal, Y., Maghfirah, S., Rinidar, R., Azhar, A., Asmilia, N., and Erina, E. 2017. Antitrypanosoma activity of ethanolic extract of neem leaf (Azadirachta indica) on Trypanosoma evansi in Rats (Rattus norvegicus). Jurnal Kedokteran Hewan. 11(1): 27-30.
- Innih. S.O., Eze, I.G., Ekpruke, D.C, and Baxter, D., Grillo, D. 2014. The effect of aqueous extract of neem (*Azadirachta indica*) leaves on liver functions of wistar rats. A Peer-review. *Journal of Biomedical Science*. 13(2):61-66.
- Kadiri, S., Arije, A, and Salako, L.B. 1999. Traditional herbal preparations and acute renal failure in South West Nigeria. *Tropical Doctor*. 29: 244-246.
- Kale, B.P., Kothekar, M.A., Tayade, H.P., Jaju, J.B., and Mateenuddin, M. 2003. Effect of aqueous extract of *Azadirachta indica* leaves on hepatotoxicity induced by antitubercular drugs in rats. *Indian Journal of Pharmacology* 35:177-180.
- Karira, P.G., Rukunga, A.W., Wannyonvi, A.W., Muregi, F.M., Gathirwa, J.W., and Omar, S.A. 2004. Antiplasmodial activity and toxicity of extract of plants used in traditional malaria

therapy in Mem and Kifili districts of Kenya. Journal Ethnopharmacology 34:160-168.

- Kasno, P.A. 2008. Pathology of Liver and Extra Hepatic Bile Ducts. Semarang: Balai Penerbit Universitas Diponegoro, Semarang.
- Katsayal, U.A., Nadabo, A.Y., and Isiorho, V.J. 2008. Effects of methanol extract of Azadirachta indica leaves on the histology of liver and kidney of wistar rats. Nigerian Journal of Pharmaceutical Sciences 7(1):9-14.
- Lazuardi, M. 2008. Histological structure of kidney and liver of trypanosomiasis suffered from trypanosomiasis after berenil® treatment. Jurnal Media Peternakan. 31(1):14-21.
- Luckins, A.G. 1996. Problems associated with infection caused by T. evansi in Asia. Proc Seminar on Diagnostic Techniques for T.evansi in Indonesia. Balitvet, Bogor 10-17.
- Mbaya, A., H. Kumshe, and Nwosu, O.C 2012. The mechanisms of anaemia intrypanosomosis: A Review, Anemia, D. Silverberg (Ed.), ISBN: 978-953-51-0138-3, InTech, Available from: http://www.intechopen.com/books/anemia/themechanisms-of-anaemia-in-trypanosomosis-areview.
- Mitchell, R.N., Kumar, V., Abbas, A.K., and Fausto, N. 2008. Cellular adaptation, cell injure and death in: Pocket Book of Pathological Base of Diseases, EGC, Jakarta.
- Nzelibe, C.H., Habila, N., and Agbaji, S.A. 2013. Sinergy of Azadirachta indica seed and Tridax Wang, Y., Wang, M., and Field, M.C. 2010. procumbens leaf extracts induced death of Trypanosoma evansi. International Journal of Traditional and Natural Medicines 3(1):11-18.
- Oktavianti, R., Harini, M. and Handajani, S.N. 2005. Histological structure of rat (Mus musculus L.) liver after oral administration of aspartam. Enviro. 5: 30-31.
- Robbins, S.L., Cotran, R.S., and Kumar, V. 2007. Cellular Injure, Adaptation, and death. In: Textbook of Patology, vol 1. EGC, Jakarta.
- Shehu, A.S., Ibrahim, D.G.N., Esievo, N.A.K., Mohammed, G. 2006. Pathology of experimental Trypanosoma evansi infection in savannah brow buck. Pakistan Journal of Biological Sciences. 9(3):522-525.

- Sonyafitri D. 2006. Investigation of insecticide ability of neem (Azadirachta indica A. Juss) leaves and mindi (Melia azedarach L.) leave extract on the development of storage insect pest Sitophilus zeamais Motsch. Thesis. Bogor Agricultural University, Bogor.
- Stevenson, P., Okech, G., Mwendia, C., and Sones, K.R. 2000. Comparison of the isometamedium- based trypanocidal drug samorin®, and veridium® in cattle under field conditions at Nguruman, Kenya. Acta Tropical 7:195-201.
- Subiyakto. 2009. Neem seed extract as plant pesticide: problems, potential, and developmental strategy. Jurnal Perspektif. 8(2):108-116.
- Sukanto, I.P., Payne, R.C, and Graydon, R. 1988. Trypanosomiasis in Madura parasitology and serological survey. Jurnal Penyakit Hewan. 19(13):14-16.
- Syarmalina and Laksmitawati, D.R. 2005. Antibacterial testing of neem (Azadirachta indica A. Juss) leaf against bacteria. Proceeding of National Seminar on Medicinal Plant in Indonesia, Bogor. 274-276.
- Wahyuningsih, H.M.S., Mubarika, S., Bolhui, H.L.R Nooter, K., and Wahyuono, S. 2002. In vitro cytotoxic of neem (Azadirachta indica A. Juss) leaf extracts on several type of human cancer cell lines. J. Kedokteran. 10(3):16-20.
- Trypanosoma brucei: Trypanosome-specific endoplasmic reticulum proteins involved in variant surface glycoprotein expression. Experimental Parasitology 125:208-221.
- Widodo, S., Sajuthi, D., Choliq, C., Wijaya, A., Wulansari, R., Lelana, R.P.A. 2012. Clinical Diagnostic for Small Animal Clinic. IPB Press, Bogor.
- Verdillo, J.C., Lazaro, J.V., Abes, N.S., and Mingala, C.N. 2012. Comparative virulence of three Trypanosoma evansi isolates from water buffaloes in the Philippines. Exp. Parasitol. 130(2):130-4.