Profile of Clinical, Dermoscopic, Histopathological Feature Seborrheic Keratosis in Sanglah General Hospital Period January 2016-December 2017

Putu Indah Andriani¹, Made Hasri Dewi, Made Swastika Adiguna Department of Dermatology and Venereology, Faculty of Medicine Udayana University/Sanglah General Hospital, Denpasar, Indonesia

Keywords: Seborrheic Keratosis, Clinical, Dermoscopic, Histopathological

Abstract: Seborrheic Keratosis (SK) is one of the most common epidermal tumor on the skin. The clinical presentation can be quite variable. Even though SK is presently one of the most common cosmetic skin problem, there is lack data relating its clinical, dermoscopic, and histopathologic correlation. The aim of this study to provide useful information about the clinical profile, dermoscopic, histopathological feature of SK. This retrospective study obtained data from medical record patients SK at out-patient clinic Sanglah General Hospital during January 2016 until December 2017. The new SK cases on in January 2016 until December 2017 were 53 cases. There were 21 male and 32 female. SK most commonly occurs at the age over 60 years old (35%). SK lession commonly found on the sun exposed area like face (47%) and neck (50%). SK most commonly occured on patients had history of sun exposure more than 2 hours/day (45%). Positive family history was found on 37 cases (69%). The most common SK subtype was dermatosis papulo nigra (56%), followed by melanoacanthoma or pigmented SK in 10 subjects (18,8%), common SK in 9 subjects (16,9%), and irritated SK in 4 subjects (7,54%). In this study only 2 subtype SK done dermoscopic and histopathological examination (melanoacanthoma and irritated SK). The most common dermoscopic finding seen in melanoacanthoma SK were millia like cvst in 10 subjects (90%), comedo like opening in 10 subjects (90%), gyri and sulci in 10 subject (90%). The most common dermoscopic finding seen in irritated SK were millia like cyst in 3 subjects (100%), comedo like opening in 3 subjects (100%), gyri & sulci in 3 subject (100%), and also haipin vessel in 1 subject (33,3%). There was correlation between dermoscopy and histopatology finding in these report.

1 INTRODUCTION

SK is one of the most common epidermal tumor of the skin that affects both sexes and usually arises in individual older than 50 years. It present as sharphy demarcated, slightly raised brownish patches or plaquae, usually on sun-exposed surface of the skin. Many individual with SK have a positive familly history. SK demostrated irregularities in the expression of the apoptosis markers of p53 and Bcl-2, though no genetic locul or chromosomal imbalance has been detected to date (Thomas, Swanson, and Lee, 2008; Roh *et al.*, 2016). Family history of SKs should be sought if there are multiple SKs and if associated with an early age of onset.³ The other possible risk factor for SK is viral infection like human pappiloma virus (HPV) based on clinical similarities to warts (Thomas, Swanson, and Lee, 2008; Roh et al., 2016).

Based on the clinical and histopathological SK can be devided into six mayor subtype: common SK, reticulated (adenoid) SK, stucco SK, pigmented (melanoacanthoma) SK, dermatosis papula nigra SK, clonal SK, and irritated SK (Thomas, Swanson, and Lee, 2008). Despite the diagnosis is most often clinically straight-forward, somes SK casess also need dermoscopic and histophatoloigy examination besause the tumor can mimic the other premalignant or malignant lession (Park, Park, and Cho, 2011; Kim *et al.*, 2013). Dermoscopic examination reveal specific criteria according to the particular histological architecture.

This study describes the clinical, typical dermoscopic features of Sk along with theirs histopathological correlations of SK.

Andriani, P., Dewi, M. and Adiguna, M.

In Proceedings of the 23rd Regional Conference of Dermatology (RCD 2018), pages 23-27

ISBN: 978-989-758-494-7

Copyright © 2021 by SCITEPRESS - Science and Technology Publications, Lda. All rights reserved

Profile of Clinical, Dermoscopic, Histopathological Feature Seborrheic Keratosis in Sanglah General Hospital Period January 2016-December 2017. DOI: 10.5220/0008149900230027

2 METHOD

This restrospective study obtained data from medical record patients SK at out-patient clinic Sanglah General Hospital during January 2016 until December 2017. Data got from medical record patients consits with clinical diagnose of SK, description of dermoscopic and histopathological images in these patients. All patients who diagnosed with SK were subjected to get information from medical record about the age, gender, history of sun exposure a day (outdoor occupations and hobbies), family history of SK, clinical evaluation of the SK regarding the site and the subtype SK (common SK, reticulated or adenoid SK, stucco SK, pigmented or melanoacanthoma SK, dermatosis papula nigra SK, clonal SK, and irritated SK). Evaluation the spesific dermoscopic features of SK such as fissure and ridges or gyri and sulci, haipin vessels, comedo-like opening, milia-like cyst. Evaluation histopathological features of SK such as papillomatous surface of the epidermis, hyperkeratosis or parakeratosis, epidermal cysts, horn cyst, enlarged cappilaries of dermal papillae, increased melanin number, squamous edies and keratin filled invagination. Photographic documentation of clinical type, dermoscopic and histophatological features were got from case reports of SK patients in that period.

The subjects demographic data (ie gender, age range, location, subtye of SK, family history of SK, and history sun exposure) were presented as number and pecentage. Statistical significance the frequency of dermoscopic and histopathologic feature in SK was assessed using chi-squared. The cutoff for statistical significance was set at p<0,001. Analyzed using the SPSS version 21.0 for windows

3 RESULTS

The new SK cases on in January 2016 until December 2017 were 53 cases. There were 21 male and 32 female. The age range from 19-76 years, the mean age 49,75. SK most commonly occurs at the age over 60 years in 19 subjects (35%). SK lession commonly found on the sun exposed area like face in 25 subjects (47%) and neck in 27 subjects (50%). The other location were on the back in 13 subjects (24,5%), on the chest in 7 subjects (11,3%), on the lower extremities 4 subjects (7,5%), and there were only 1 subject (1,88%) on each location like abdoment, symphisis, inguinal and labia majora. The most

common SK subtype was dermatosis papulo nigra in 30 subjects (56%) followed by melanoacanthoma or pigmented SK in 10 subjects (18,8%), common SK in 9 subjects (16,9%), and irritated SK in 4 subjects (7,54%). Positive family history was found on 37 subjects (69,8%). SK cases most commony occured on patients had history of sun exposure more than 2 hours/day in 24 subjects (45,2%). Table 1. Demostrate the demografic data of subjects.

In this study only 2 subtype SK done dermoscopic histopathological examination and (melanoacanthoma and irritated SK). The most common dermoscopic finding seen in 11 subjects melanoacanthoma SK were millia like cyst in 10 subjects (90%), comedo like opening in 10 subjects (90%), and also gyr & sulci in 11 subject (100%). Only 2 cases of melanoacathoma SK done histopathology examination. The most common histopathology finding seen in melanoacanthoma SK were epidermal cyst or keratin filled invagination in 2 subjects (100%), horn cyst in 2 subjects (100%), parakerosis, hyperkeratosis, akantosis and papillomatosis in 2 subjects (100%), and increase of melanin number in 1 subject (50%). The presence of millia like cyst was statistically significant with epidermal cyst, presence of comedo like opening was statistically significant with horn cyst, presence of gyri & sulcus was statistically significant with hyperkeratosis, parakerosis, akantosis and papillomatosis (p < 0,001). The most common dermoscopic finding seen in 3 sujects irritated SK were millia like cyst in 3 subjects (100%), comedo like opening in 3 subjects (100%), gyri & sulci in 3 subject (100%), and also hairpin vessel in 1 subject (33,3%). All of the 3 subjects irritated SK done histopathology examination. The most common histopathology finding seen in irritated SK were epidermal cyst or keratin filled invagination in 3 subject (100%), horn cyst in 3 subject (100%), hyperkeratosis, parakerosis, akantosis and papillomatosis in 3 subject (100%), enlarge capillaries in 1 subject (33,3%), inflamation infiltrate lymphocyte and neutrophil in 1 subject (33,3%), and squmous edies in 2 subjects (66,6%). The presence of millia like cyst was statistically significant with epidermal cyst, presence of comedo like opening was statistically significant with horn cyst, presence of gyri & sulcus was statistically significant with hyperkeratosis, parakerosis, akantosis and papillomatosis, presence of hairpin vessel was statistically significant with enlarge capillaries (p < p)0,001). Table 2 Demostrate the crosstabulation frequency dermoscopic and histopathologic feature

seen in melanoacanthoma and irritated SK using chaisquared test.

Variable	Subject (n)	Percenta ge		
Gender Male Female	21 32	39,6% 60,3%		
Age Range (years) 10-20 years 21-30 years 31-40 years 41-50 years 51-60 years >60 years	2 1 15 8 8 19	3,7% 1,8% 28,3% 15,1% 15,1% 35,8%		

Location Face Neck Back Chest Abdoment Upper extremities Lower extremities Symphisis Inguinal Labia majora	25 27 7 13 1 6 4 1 1	47,1% 50,9% 13,2% 24,5% 1,8% 11,3% 7,5% 1,8% 1,8% 1,8%
Subtype SK		
Dermatosis papulo	30	56,6%
nigra Irritated	4	7,5%
Melanoacanthoma or pigmented	10	18,8%
Common	9	16,9%
Family History of SK Positive		
Negative	37	69,8%
	16	30,1%
History of Sun		
Exposure	10	10.00/
<1 hour/day	10	18,8%
1-2 hours/day >2 hours/day	19 24	35,8% 45,2%
-2 nouis/uay	24	43,270

Table 2: Crosstabulation Frequency Dermoscopic*Histopathologic Feature in Melanoacanthoma & Irritated SK using Chi-Squared Test.

Dermoscopic Melanoacan- thom SK	Histopathologic Melanoacanthoma SK (2 subjects)			p- value	Dermoscop ic Irritated SK	Histopathologic Irritated SK (3 subjects)			p- value		
(2 subjects)	EC	HC	HP	EC		(3 subjects)	EC	HC	HP	EC	
ML	2	0	0	0	< 0.00	ML	3	0	0	0	< 0.00
					1						1
CL	0	2	0	0	< 0.00	CL	0	3	0	0	< 0.00
					1						1
GS	0	0	2	0	< 0.00	GS	0	0	3	0	< 0.00
					1						1
HV	0	0	0	0		HV	0	0	0	1	< 0.00
											1
Total	2	2	2	0		Total	3	3	3	1	

ML : Millia Like Cyst, CL : Comedo Like Opening, GS: Gyri & Sulcus, HV: Hairpin Vessel, EC: Epidermal Cyst, HC: Horn Cyst, HP: Hyperkeratosis, Papilomatosis, EC: Enlarge Capillaries



Figure 1: Dermoscopic image of irriated SK presenting milia like cysts, hyperkeratosis, comedo like openings, fissures, ridges, gyri and sulcus.

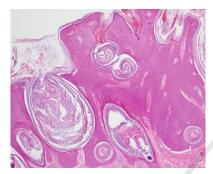

Figure 2: Histopatologic image of irritated SK presenting keratin filled invagination or epidermal cyst, horn cyst, and squmous eddies.

4 DISCUSSION

A study conducted by Alapatt et al on 50 participants reported the peak incidence of SK was 31-50 years (Alpatt, Sukumar, and Bhat, 2016). A Korean study by Kwon et al, has reported that 88,1% of Korean male aged 40-70 years had at least one lession (Kwon *et al.*, 2003). SK in this study mostly occur in middleaged individuals, the peak incidence in this study was over 60 years.

Gender distribution of SK in this study more common in female than male with ratio 1.5:1. In some study slight female preponderance of SK was seen. A study conducted by Alapatt et al show that female preponderance of 76% SK cases (Alapatt, Sukumar, and Bhat, 2016). This condition could be due to the fact that women usually seek dermatological advice due to cosmetic concern more than man.

There are many risk factors have been implicated in the etiology of SK. Many inidividual of SKs have a positive family for the condition. SKs demostrate irregularities in the expressions in the apoptosis markers p53 and Bcl-2, though no genetic locus or chromosomal imbalance has been detected (Thomas, Swanson, and Lee, 2008). Family history associated

with multiple seborrhoeic keratoses on early age of onset. Genetic predisposition inherited SK associated with an autosomal dominant trait. Activating mutations in FGFR3 which provide proliferative signals to keratinocytes, increased expression of Bcl2 and Ki-67, increased DNp63a expression and activating PIK3CA mutations has been noted in the pathogenesis of SK. Increased expression of keratinocyte derived Endothelin I mediated by TNF α and Endothelin Converting Enzyme 1α (ECE 1α) is linked to pigmentation seen in SK (Shariff, Balamurugan, and Saravanan, 2017). In this study positive family history was found on 37 cases (69%). From 37 cases who had postive family history only 2 subjects (5,4%) occured on early age onset at age range 10-20 years, 7 subjects (18,9%) occured at age range 31-40 years, and the other occured at age more than 40 years.

Sunlight and Human Papilloma Virus (HPV) has been implicated in the risk factors of seborrhoeic keratosis (Shariff, Balamurugan, and Saravanan, 2017). Hafner et al, reported that UV-light-induced mutations of the gene encoding FGFR3 may contribute to formation of SK (Roh et al., 2016). In this study only investigate the riks factor of sun exposore. The most common location of SK lession in this study on the sun exposed area like face (47%)and neck (50%). SK cases most commony occured on patients had history of sun expose more than 2 hours/day (45%). This result simillar with study conducted on Korea males by Kwon et al on 303 volunteers aged 40-70 years, which showed cumulative sunlight exposure to be a contributing factor (Alapatt, Sukumar, and Bhat, 2016).

Our study showed the highest incidence of SK was dermatosis papulo nigra (56%), followed by melanoacanthoma or pigmented SK in 10 subjects (18,8%), common SK in 9 subjects (16,9%), and irritated SK in 4 subjects (7,54%). In this study only subtype SK done dermoscopic 2 and histopathological examination (melanoacanthoma and irritated SK) because this type of SK usally the other pigmented mimic lesion like nevomelanocytic nevus and melanoma.

Melanoacanthoma is a heavily pigmented variant of SK, histopathologically characterized by increased large, dendritic, melanin-rich melnocyte throuhout tumor. The heavy pigmentation the of melanoachantoma masks dermoscopic finding, rendering it almost impossible to differentiate this condition from melanoma and other pigmented skin lesions like melanoma (Minagawa, 2017). The most common dermoscopic finding seen in melanoacanthoma SK were millia like cyst in 10

subjects (90%), comedo like opening in 10 subjects (90%), and also gyr & sulci in 10 subject (90%). Only 2 cases of melanoacathoma SK done histopathology examination. The most common histopathology finding seen in melanoacanthoma SK were epidermal cyst or keratin filled invagination in 2 subjects (100%), horn cyst in 2 subjects (100%), hyperkeratosis, parakerosis, akantosis and papillomatosis in 2 subjects (100%), and increase of melanin number in 1 subject (50%). The presence of millia like cyst was statistically significant with epidermal cyst (100%), presence of comedo like opening was statistically significant with horn cyst (100%), presence of gyri & sulcus was statistically significant hyperkeratosis, parakerosis, with akantosis and papillomatosis (100%) with p < 0.001. These finding similar with the previous study by Alapatt et al showed that milia like cysts in dermoscopy corespond to epidermal cyst (100%), presence of gyri & sulcus corespond to papillomatosis (89%), and the other features of histopathologic were horn cyst in 32,30% of the cases, pigmentation in 74,20% of the cases, acanthosis in 18% of the cases, and hyperkeratosis in 58,10% of cases (Alapatt, Sukumar, and Bhat, 2016).

The most common dermoscopic finding seen in irritated SK in this study were millia like cyst in 3 subjects (100%), comedo like opening in 3 subjects (100%), gyri & sulci in 3 subject (100%), and also haipin vessel in 1 subject (33,3%). The most common histopathology finding seen in irritated SK in this study were epidermal cyst or keratin filled invagination in 3 subject (100%), horn cyst in 3 parakerosis, subject (100%),hyperkeratosis, akantosis and papillomatosis in 3 subject (100%), enlarge capillaries in 1 subject (33,3%), inflamation infiltrate lymphocyte and neutrophil in 1 subject (33,3%), and squmous edies in 2 subjects (66,6%). The presence of millia like cyst was statistically significant with epidermal cyst (100%), presence of comedo like opening was statistically significant with horn cyst (100%), presence of gyri & sulcus was significant with statistically hyperkeratosis, parakerosis, akantosis and papillomatosis (100%), presence of hairpin vessel was statistically significant with enlarge capillaries (100%) with p < 0,001. Irritated SK have two histopathological characteristic, numerous squmous eddies and ploriferation of the downward epidermis. Dermoscopic finding of irritated SK usually not only typical demoscopic image like the other type SK but also can found pinkish structures on white background (Minagawa, 2017).

5 CONCLUSIONS

Clinical profile SK in this study most commonly occured on age over 60 years, female subjects, location on sun exposed area like face and neck, in subjects who had history of sun exposured more than 2 hous/day. Highest incidence of SK was dermatosis papulo nigra (56%), followed by melanoacanthoma or pigmented SK in 10 subjects (18,8%), common SK in 9 subjects (16,9%), and irritated SK in 4 subjects (7,54%). There was correlation between dermoscopy and histopatology finding of SK in these study.

REFERENCES

- Thomas, V.D., Swanson, A.N., Lee, K.K., In Wolff, K., Goldsmith, L.A., Katz, S.I., Gilchrest, B.A., Paller, A.S., Leffell, D.J., editor., 2008. *Fitzpatrick's Dermatology in General Medicine*, ed 7. New York: McGraw Hill, p.1054-1056
- Roh, N.K., Hahn, H.J., Lee, Y.W., Choe, Y.B., Ahn, K.J., 2016. Clinical and Histopathological Investigation of Seborrheic Keratosis. *Ann Dermatol*, 28(2), pp. 152-158
- Shariff, V.N.S.A., Balamurugan, L., Saravanan, N., 2017. Seborrhoeic Keratosis With Autosomal Dominat Inheritance- A Rare Case Report. *International Journal* of Research in Medical Sciences, 5(3), pp. 1138-1141
- Kim, H.Y., Kim, H.S., Cho, E.B., Park, E.J., Kim, K.H., Kim, K.J., 2013. A Clinicohistopathological Study on The Lession Resembling Seborrheic Keratoses of the Face. *Korean J Dermatol*, 51, pp. 494-500
- Park, S.Y., Park, H.S., Cho, K.H., 2011. Clinical and Histopathologic Study of Seboorheic Keratosis. *Korean* J Dermatol, 49, pp. 12-19
- Alapatt, G.F., Sukumar, D., Bhat, M.R., 2016. A Clinicopathological and Dermoscopic Correlation of Seborrheic Keratosis. *Indian Journal of Dermatology*, 61, pp. 622-627
- Kwon, O.S., Hwang, E.J., Bae, J.H., Park, H.E., Lee, J.C., Youn, J.L., et al., 2003. Seborrheic Keratosis in The Korean Males: Causative Role of Sunlight. Photodermatol Photoimmunol Photomed, 19, pp. 73-80
- Minagawa, A. 2017. *The Journal of Dermatology*, 44, pp. 518-524